

# Successful Treatment of Collagenous Gastritis in a Child With a Gluten-Free Diet

Raza U. Bajwa, MD; Aditya Joshi, MD, MPH; Janice B. Heikenen, MD

## ABSTRACT

Collagenous gastritis is a rarely encountered disease entity first described in 1989, and it is very rarely reported in children. We report the case of a 13-year-old boy with clinical, endoscopic, and histological findings of collagenous gastritis who reported rapid and sustained symptom resolution on a gluten-free diet.

## INTRODUCTION

Collagenous gastritis (CG) is a rarely encountered disease entity first described by Colletti and Trainer in 1989.<sup>1</sup> Few of the subsequently published case reports involve children.<sup>2,3</sup> Although clinical symptoms and endoscopic findings are variable, diagnosis is based on standard histological criteria from an intestinal mucosal biopsy specimen.<sup>3</sup> The etiology, pathogenesis, and natural history of CG remain unclear. A variety of therapeutic interventions have been attempted without uniform improvement. We report a 13-year-old boy with clinical, endoscopic, and histological findings of CG who reported rapid and sustained symptom resolution on a gluten-free diet.

## CASE PRESENTATION

A 13-year-old boy with no prior medical illness presented with a 6-month history of generalized abdominal pain; frequent loose, nonbloody stools; and a 5-pound weight loss. Outpatient laboratory evaluation consisting of complete blood count with differential, complete metabolic panel, *Helicobacter pylori* antibodies, free T4 and TSH (thyroid-stimulating hormone), inflammatory markers, and a celiac panel (serum immunoglobulin A [IgA] lev-

els, endomysial, and tissue transglutaminase antibodies) was normal. Celiac genetics were performed due to a maternal history of “gluten sensitivity” with heterozygosity for HLA-DQ8/HLA-DQ2. Stools on several occasions were negative for bacterial and parasitic pathogens, and no occult blood was detected. A computed tomography scan of the abdomen and pelvis was unremarkable.

phly scan of the abdomen and pelvis was unremarkable.

An esophagogastroduodenoscopy with unrestricted gluten exposure was notable for diffuse nodularity involving the gastric body and fundus with antral sparing (Figure 1). The gastric body showed gastritis, and the antrum showed mild chronic gastritis. The duodenum showed normal villi and normal disaccharidases. Colonoscopy was visually normal with normal histological appearance. Histology from the upper gastrointestinal tract revealed thickening of the collagen table (Figure 2).

Following the endoscopic evaluation, the patient was placed on a gluten-free diet with symptom abatement at 1 month and resolution at 6 weeks. Repeat esophagogastroduodenoscopy at 6 months showed a subjective normalization of the fundus, with unchanged gastric body nodularity and persistent antral sparing (Figure 3). The patient’s abdominal pain resolved and his stools normalized, with resumption of appropriate weight gain. Histology showed improvement and continued normal linear growth velocity. He continues to do well on a gluten-free diet 3 years following diagnosis, with only transient diarrhea attributed to known gluten exposure.

## DISCUSSION

Collagenous gastritis (CG) is an uncommon diagnosis, particularly in children. Clinical symptoms are variable and appear to have 2 age-related subgroups. Children and young adults present with upper abdominal pain and anemia, with disease limited to the gastric mucosa. Adults generally experience watery diarrhea and can manifest with associated collagenous colitis.<sup>3-5</sup> Significant overlap occurred in our patient, as in other case reports. Collagenous enterocolitides may represent an age-related spectrum. Endoscopic findings in published case reports consist-

• • •

**Author Affiliations:** Department of Pediatrics-Hospitalist (Bajwa); Pediatrics-Resident (Joshi); Pediatrics-Gastroenterology (Heikenen); Marshfield Clinic, Marshfield, Wis.

**Corresponding Author:** Raza Bajwa, MD, Marshfield Clinic Department of Pediatrics-Hospitalist, 1000 N Oak Ave, Marshfield, WI 54449; phone 715.387.5251; fax 715.389.5757; e-mail bajwa.raza@marshfieldclinic.org.

**Figure 1.** Diffuse Nodularity Involving the Gastric Body and Fundus on Initial Endoscopy



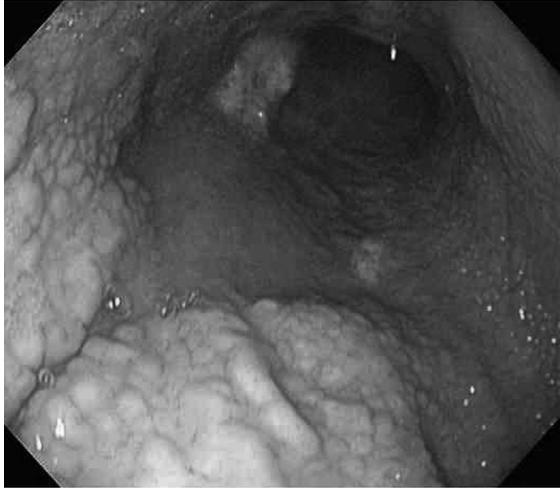

**Figure 2.** Gastric Mucosa With Thickening of Collagen Table Consistent With Collagenous Gastritis



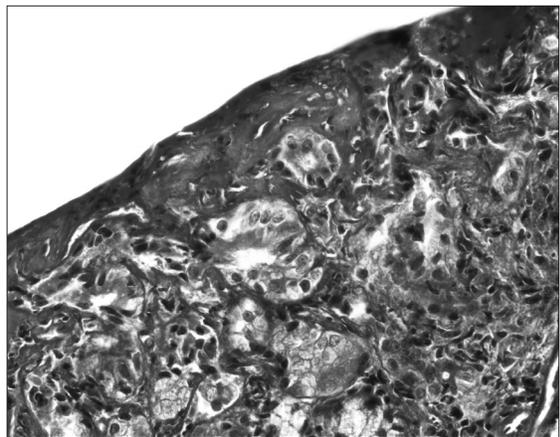

Masson trichrome stain, original magnification x400.

tently describe nodularity in the stomach along the greater curvature with variable antral sparing, and accompanying histological findings are consistent with subepithelial collagen deposition,<sup>6</sup> which also is seen in collagenous colitis and collagenous sprue. Several hypotheses have been proposed to explain the increased subepithelial collagen deposits including chronic inflammation and autoimmunity, abnormality of the pericryptal fibroblast sheath and plasma protein, and fibrinogen leakage with subsequent collagen replacement.<sup>3</sup> These mechanisms of subepithelial collagen deposition involve a reparative process in response to a prior inflammatory, infectious, or toxic insult. An intriguing possibility includes the pathogenetic role of an altered immune

**Figure 3.** Gastric Mucosa With Patchy Collagenous Involvement While on Gluten-free Diet



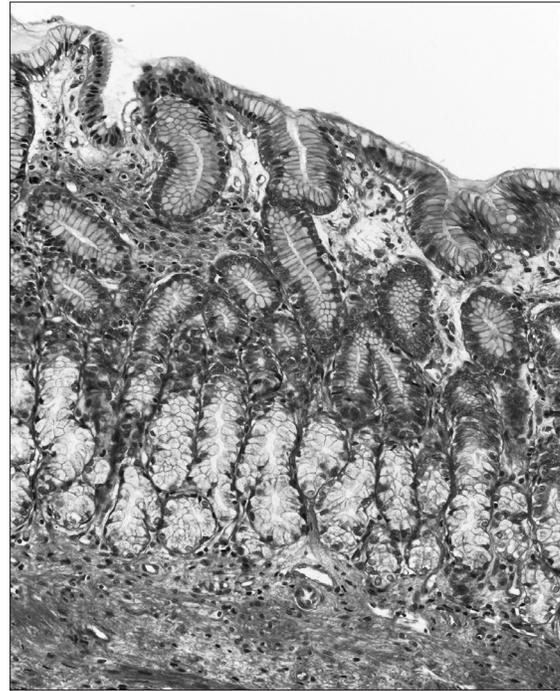

Masson trichrome stain, original magnification x400.

response to a luminal agent triggering an inflammatory response with subsequent collagen deposition.<sup>6</sup> It may be that CG is a feature of a diffuse disease process rather than a distinct disorder.<sup>3,7</sup> Celiac disease has been associated with CG in adults, although a causal relationship is unclear.<sup>8</sup> Although our patient did not have histologic evidence for celiac disease, removal of dietary gluten resulted in symptom resolution, which raises the question of the role of gluten in some individuals with CG.

There is marked variability in mucosal changes among patients with celiac disease, nonceliac gluten sensitivity, and collagenous gastritis. Celiac disease presents with an increased number of intraepithelial lymphocytes (>25 per 100 enterocytes), elongation of crypts, and partial to total villous atrophy.<sup>9</sup> In nonceliac, gluten-sensitive patients, the histological pictures show minor abnormalities with intraepithelial lymphocytes in their duodenal mucosa.<sup>10</sup> However, patients with CG have the defining feature of subepithelial collagen deposition. Arnason et al reported marked heterogeneity in associated inflammatory pattern.<sup>11</sup> In 40 patients with CG, there were increased intraepithelial lymphocytes in 5 patients, eosinophil-rich pattern was noted in 21 patients, and in 7 patients biopsy noted atrophic gastric mucosa.<sup>11</sup>

The natural course and treatment of CG is unknown. A variety of interventions including topical and systemic anti-inflammatory therapies, acid suppression, and gluten elimina-

tion have not resulted in consistent symptomatic or pathologic improvement.<sup>3</sup> In our patient, a gluten-free diet appeared to be an effective treatment for the management of his gastrointestinal symptoms. Although the precise pathogenic mechanism of CG is unknown, intraluminal gluten may be involved in the pathogenesis and/or symptoms of CG. Treatment with a gluten-free diet should be considered for pediatric patients diagnosed with CG. Further research may help uncover factors that can assist in determining whether a gluten-free diet may be efficacious for a given patient.

**Acknowledgments:** The authors thank Dr Christopher Cold and Dr Jeffrey Resnick of the Marshfield Clinic pathology department for assistance with diagnosis and slide preparation. The authors also thank Marie Fleisner of the Marshfield Clinic Research Foundation's Office of Scientific Writing and Publication for editorial assistance in preparing this manuscript.

**Funding/Support:** None declared.

**Financial Disclosures:** None declared.

## REFERENCES

1. Colletti R, Trainer T. Collagenous gastritis. *Gastroenterology*. 1989;97(6):1552-1555.
2. Kori M, Cohen S, Levine A, et al. Collagenous gastritis: a rare cause of abdominal pain and iron-deficiency anemia. *J Pediatric Gastroenterol Nutr*. 2007;45(5):603-606.
3. Brain O, Rajaguru C, Warren B, Booth J, Travis S. Collagenous gastritis: reports and systematic review. *Eur J Gastroenterol Hepatol*. 2009;21(12):1419-1424.
4. Feldman M, Friedman L, Sleisenger M. Collagenous Gastritis. In: Feldman M, Friedman LS, Brandt LJ, eds. *Sleisenger and Fordtran's Gastrointestinal and Liver Disease: Pathophysiology, Diagnosis, Management*. 7th ed. Philadelphia: Saunders-Elsevier; 2002:818.
5. Leung ST, Chandan VS, Murray JA, Wu TT. Collagenous gastritis: histopathologic features and association with other gastrointestinal diseases. *Am J Surg Pathol*. 2009;33(5):788-798.
6. Camarero C, Leon F, Colino E, et al. Collagenous colitis in children: clinicopathologic, microbiologic, and immunologic features. *J Pediatr Gastroenterol Nutr*. 2003;37(4):508-513.
7. Dohil R, Hassal E. Other Causes: Collagenous gastritis. In: Walker WA, Kleinman RE, Goulet O, Sanderson MG, Shneider BL, Sherman PM, eds. *Pediatric Gastrointestinal Diseases*. 4th ed. Hamilton, Ontario: BC Decker, Inc.; 2004:525.
8. Stancu M, De Petris G, Palumbo TP, Ley R. Collagenous gastritis associated with lymphocytic gastritis and celiac disease. *Arch Pathol Lab Med*. 2001;125(12):1579-1584.
9. Fasano A, Catassi C. Celiac disease. *N Engl J Med*. 2012;367(25):2419-2426.
10. Czaja-Bulsa G. Non coeliac gluten sensitivity—a new disease with gluten intolerance. *Clin Nutr*. 2015;34(2):189-194.
11. Arnason T, Brown I, Lauwers G. Collagenous gastritis: a morphologic and immunohistochemical study of 40 patients. *Mod Pathol*. 2015;28(4):533-544.

advancing the art & science of medicine in the midwest

**WMJ**

The mission of *WMJ* is to provide a vehicle for professional communication and continuing education for Midwest physicians and other health professionals.

*WMJ* (ISSN 1098-1861) is published by the Wisconsin Medical Society and is devoted to the interests of the medical profession and health care in the Midwest. The managing editor is responsible for overseeing the production, business operation and contents of the *WMJ*. The editorial board, chaired by the medical editor, solicits and peer reviews all scientific articles; it does not screen public health, socio-economic, or organizational articles. Although letters to the editor are reviewed by the medical editor, all signed expressions of opinion belong to the author(s) for which neither *WMJ* nor the Wisconsin Medical Society take responsibility. *WMJ* is indexed in Index Medicus, Hospital Literature Index, and Cambridge Scientific Abstracts.

For reprints of this article, contact the *WMJ* at 866.442.3800 or e-mail [wmj@wismed.org](mailto:wmj@wismed.org).

© 2015 Wisconsin Medical Society